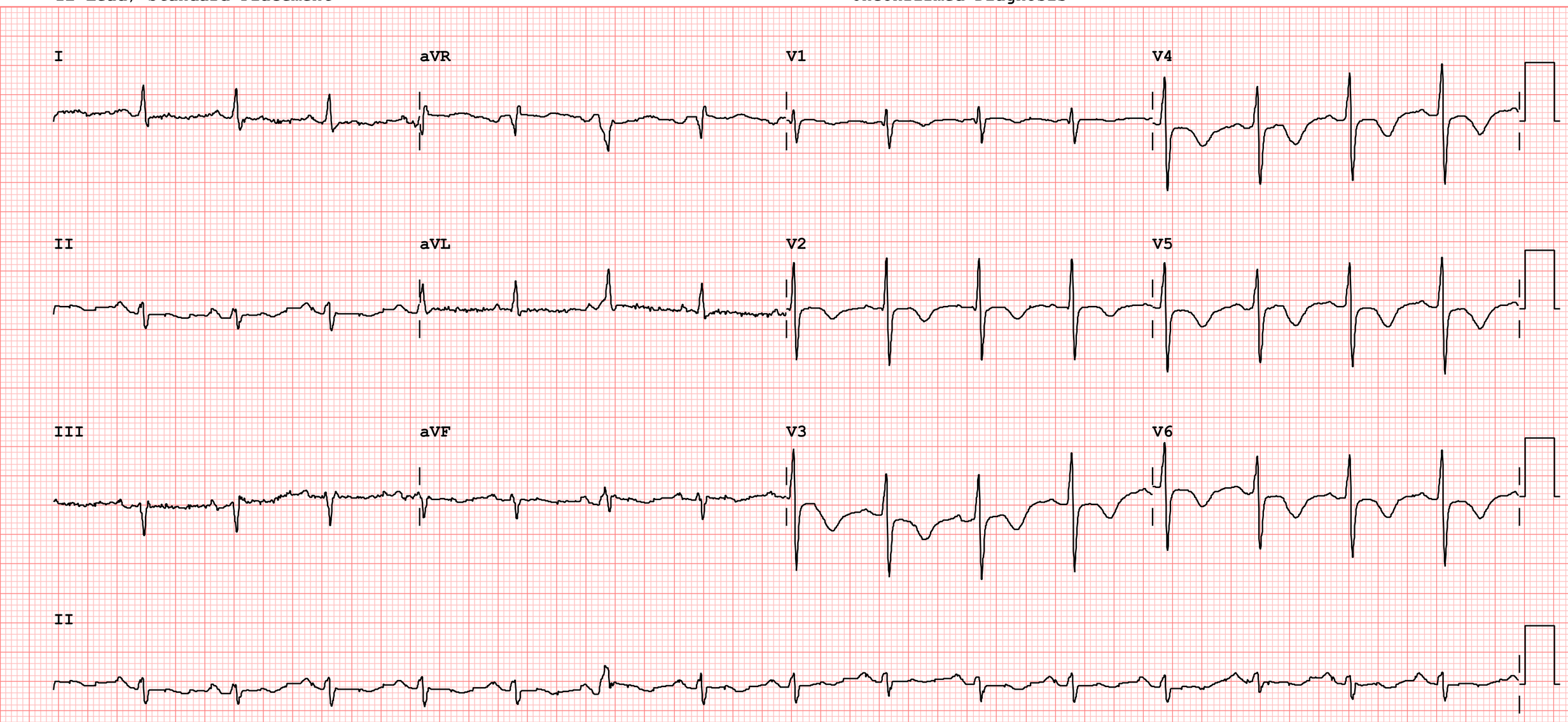
GONE RAJAIAH 20/08/2020 12:37:46

65 Years Male SRINIVASA HEART CENTRE,HNK,WGL.

Rate	94	. SINUS RHYTHM	normal P axis, V-rate 50- 99
RR	638	. BORDERLINE LEFT AXIS DEVIATION	QRS axis (-15,-29)
PR	160	. ABNORMAL R-WAVE PROGRESSION, LATE TRANSITION	QRS area<0 in V5/V6
QRSD	98	. ABNRM T, CONSIDER ISCHEMIA, ANTEROLATERAL LDS	T <-0.20mV, I aVL V2-V6
QT	438	. PROLONGED QT INTERVAL	QTc >500mS
QTcB	548		
QTcF	509		
--AXIS--			
P	36		
QRS	-25		
T	212		

- ABNORMAL ECG -

12 Lead; Standard Placement Unconfirmed Diagnosis



Device: Speed: 25 mm/sec Limb: 10 mm/mV Chest: 10.0 mm/mV F 60~ 0.15-150 Hz 100B CL P?